

THE JOURNEY THAT IS THORAX AND ABDOMEN

Amy Zalcman DVM MS DAVCR

THE THORAX



A PARADIGM SHIFT

- Diaphragm
- Cardiac Silhouette (including great vessels)
- Pulmonary arteries and veins
- Pulmonary parenchyma
- Trachea
- Mediastinum
- Pleural space
- Vertebra and ribs
- Everything else

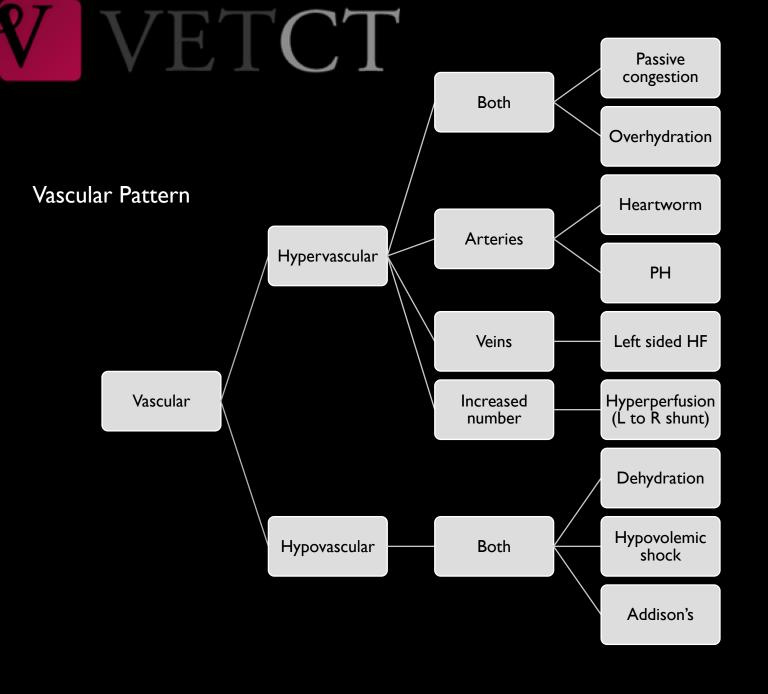

Diagnostic plan:

Echocardiogram Heartworm test

VETCT

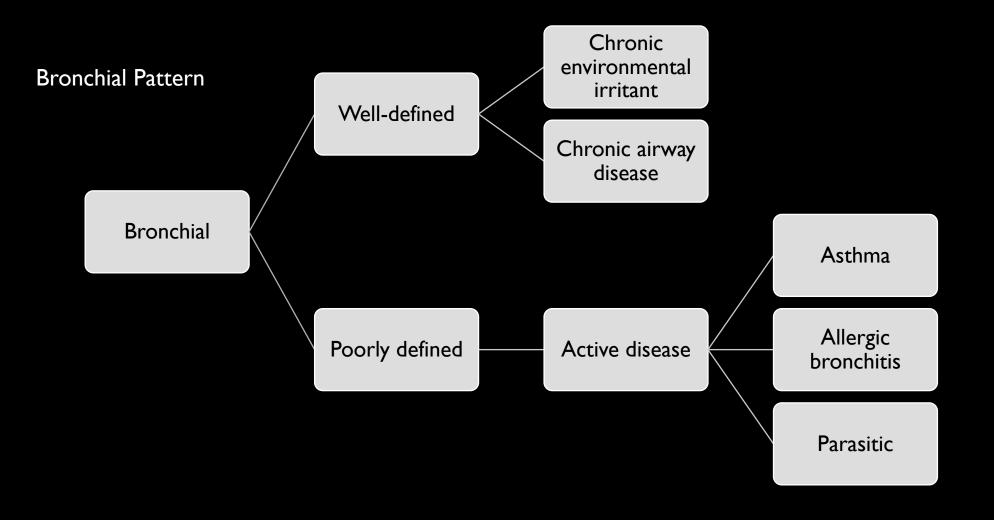

Diagnostic plan: TTW Fecal Exam

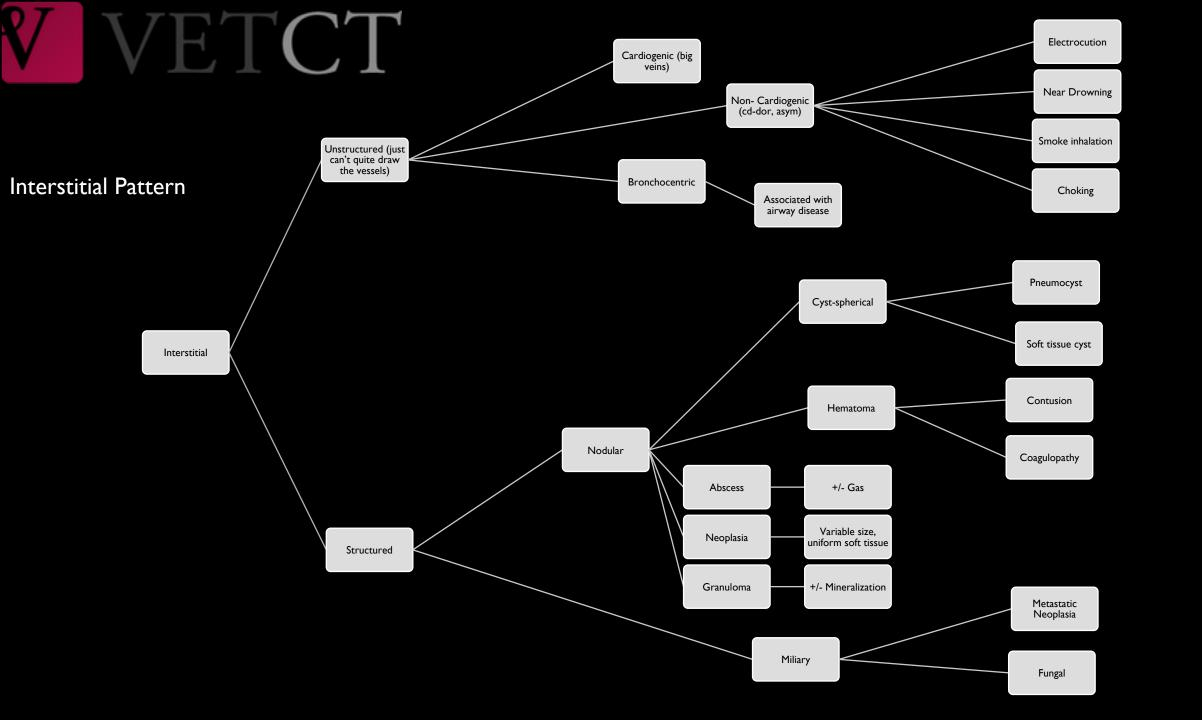

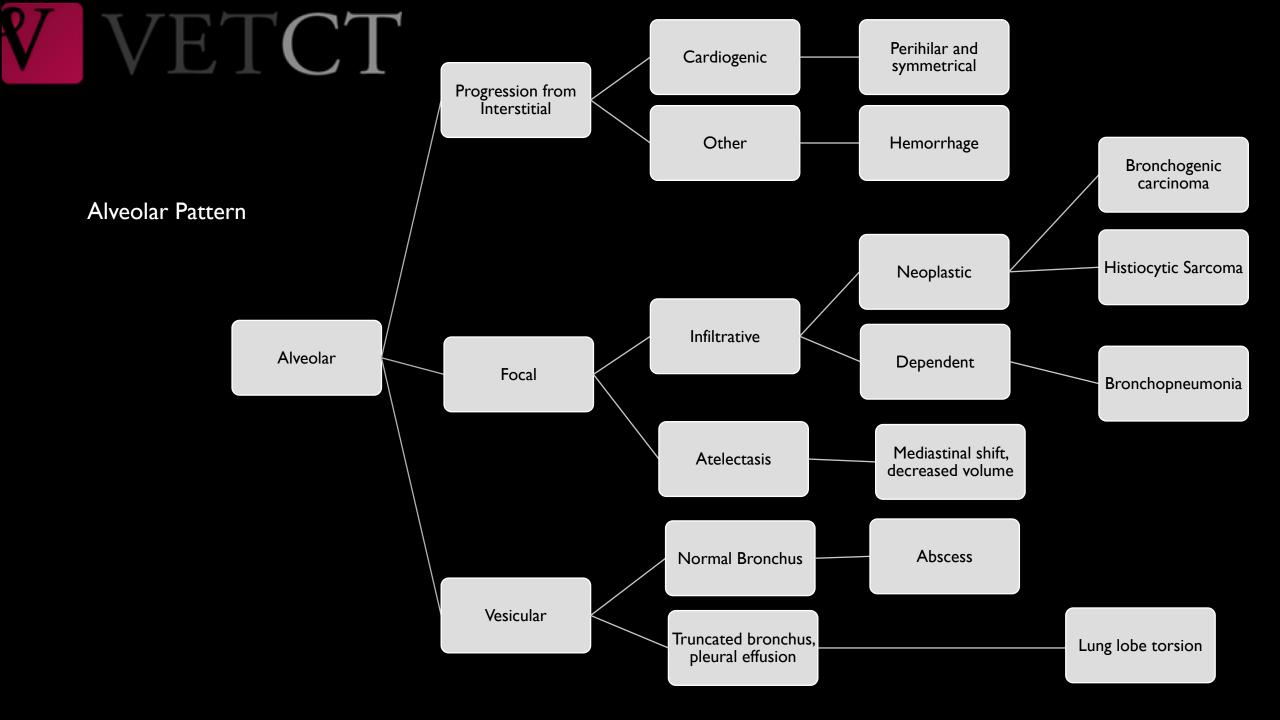



5 MO M MBD, ACUTE RESPIRATORY DISTRESS

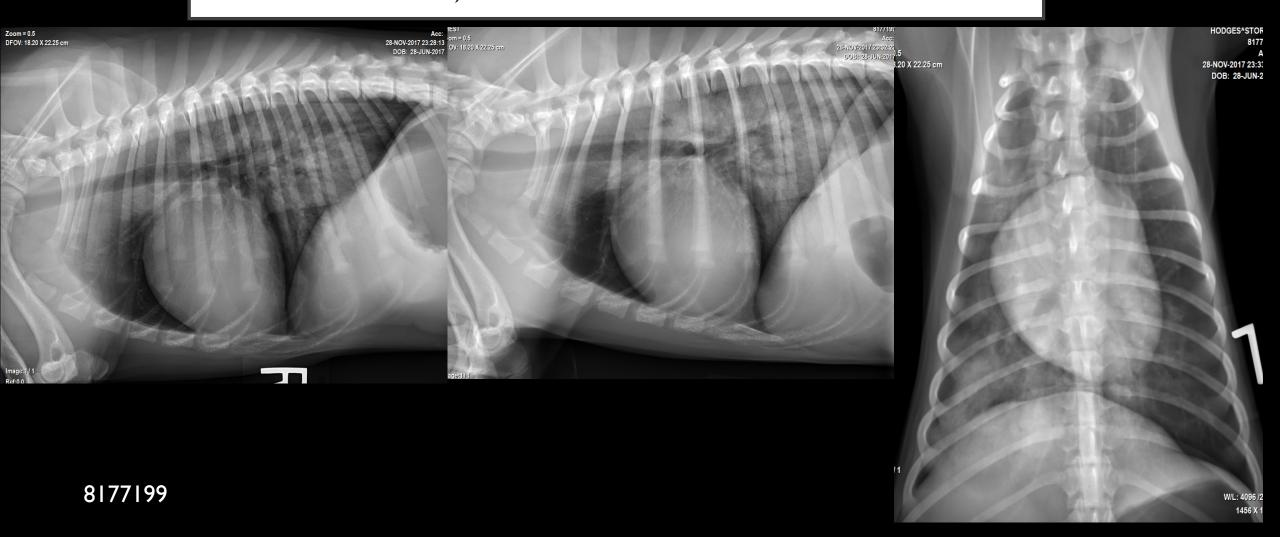



I YO MN MBD, HBC

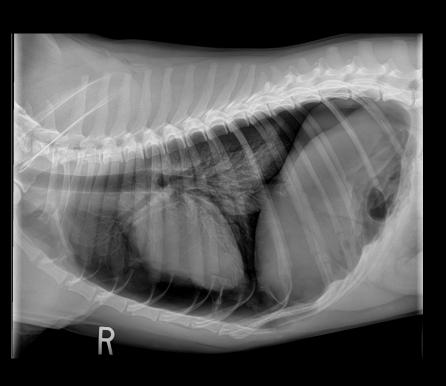

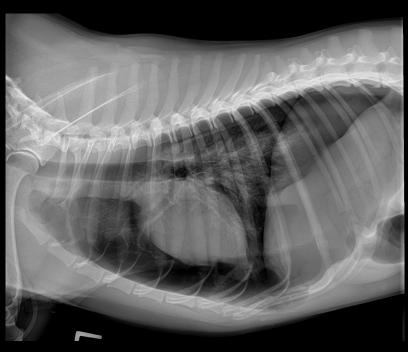

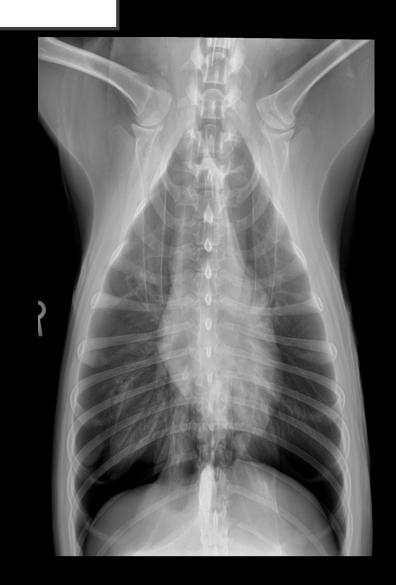



7 YO MN BLUE TICK COONHOUND, RESPIRATORY DISTRESS

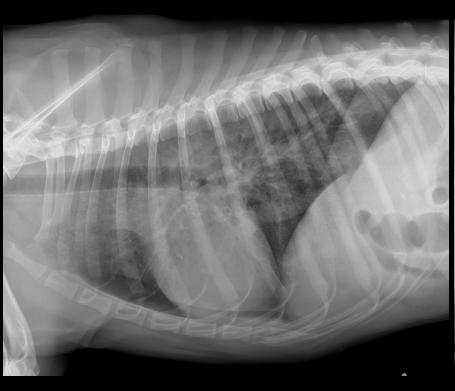

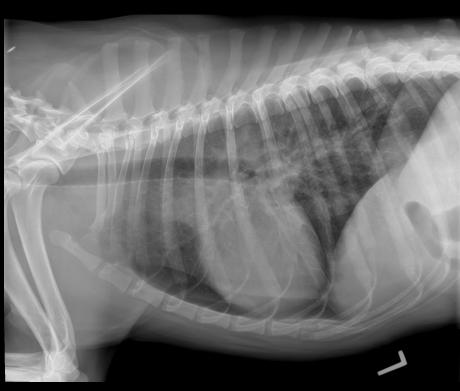

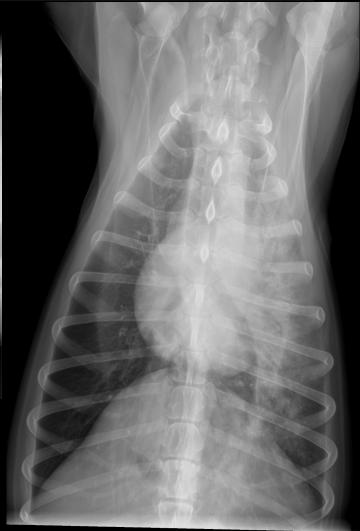



9 YO FS DSH, INCREASED RR

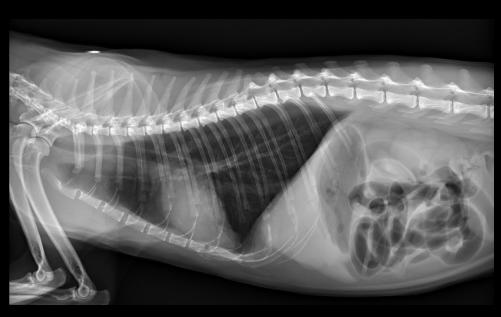

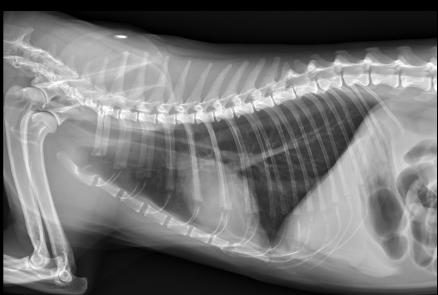

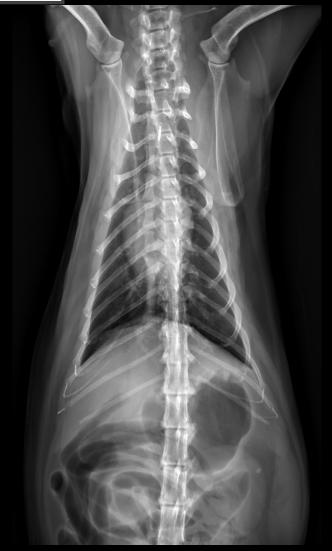



4 YO MC DLH, RECENTLY INCREASED RE

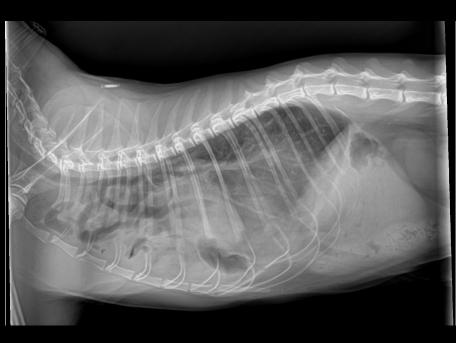

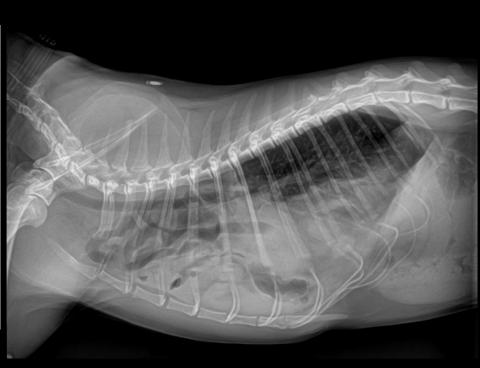

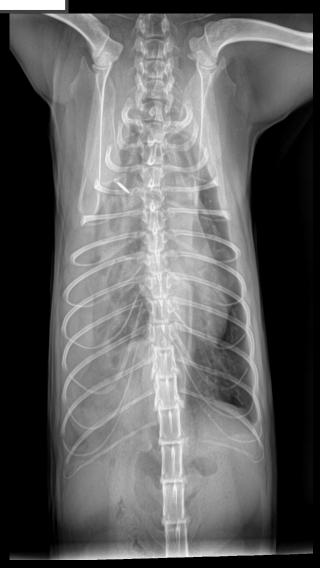

8161815



5 YO FS DSH, INCREASED RR

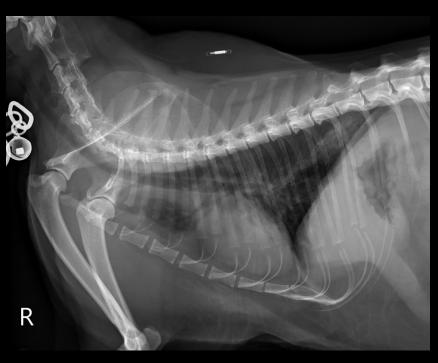

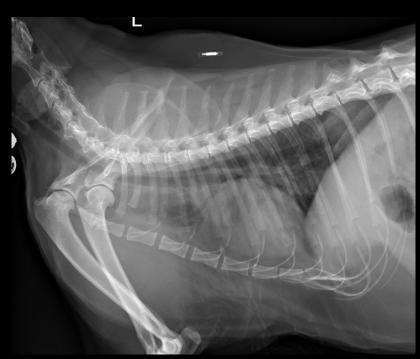

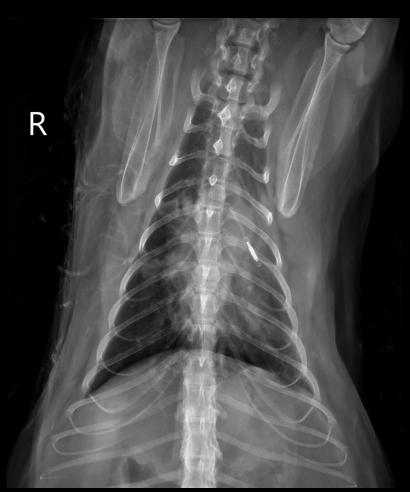



4 YO MI CHIHUAHUA, HBC

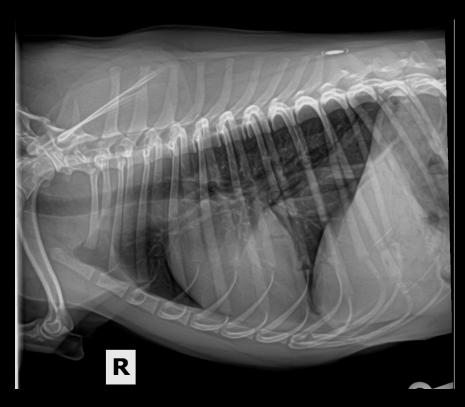

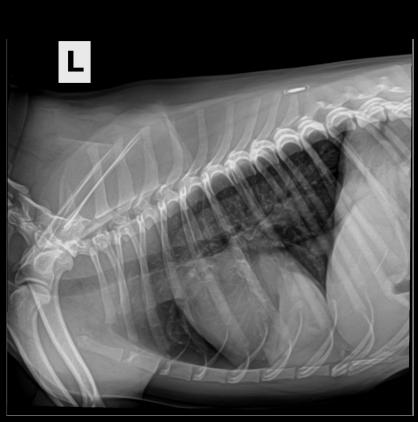

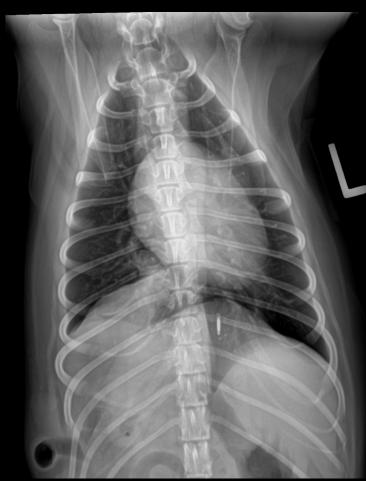



II YO MN CKCS, PROGRESSIVE COUGH

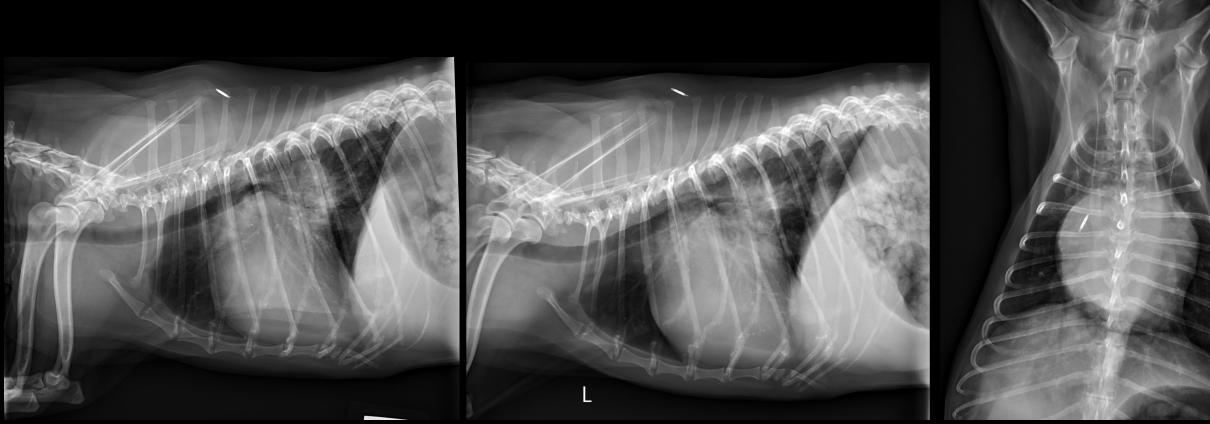

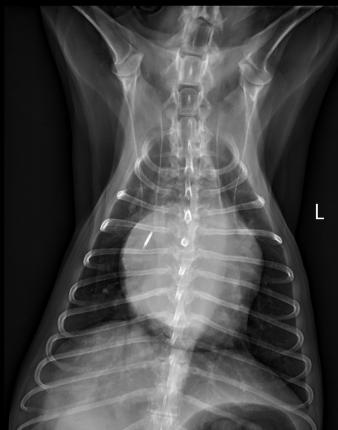



I I YO SF MALTESE, SEVERE RESPIRATORY DISTRESS

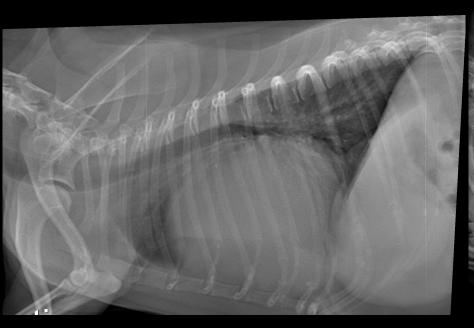

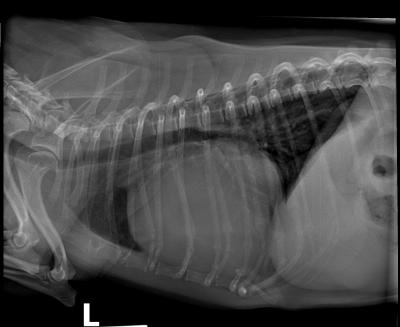

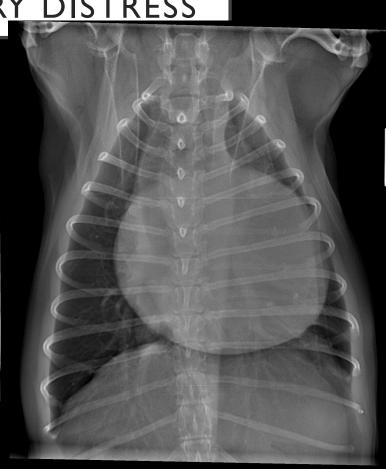



12 YO MC BASSETT, COUGHING FOR 2 DAYS

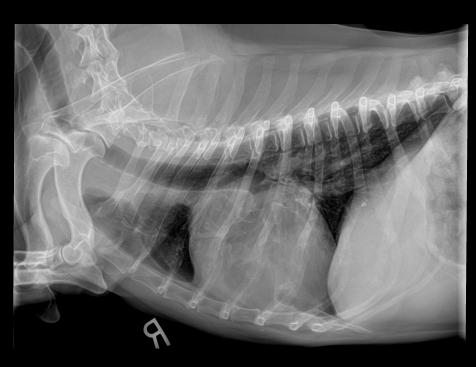

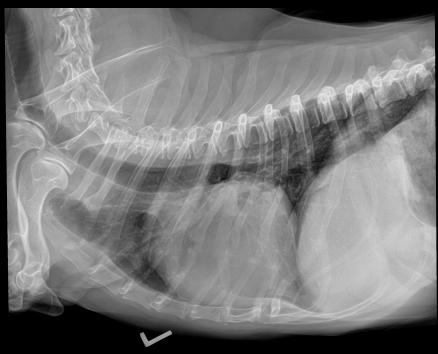

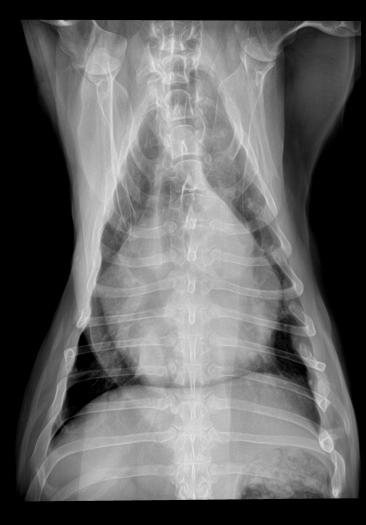



II YO MC DSH, RECENT COUGHING

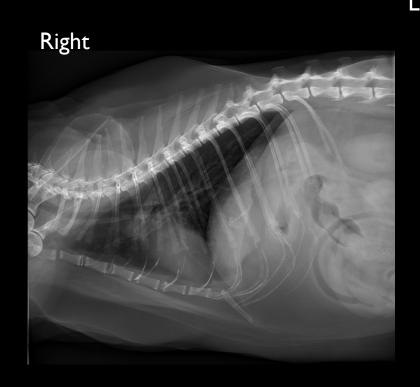

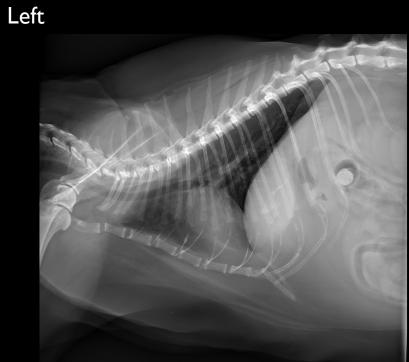

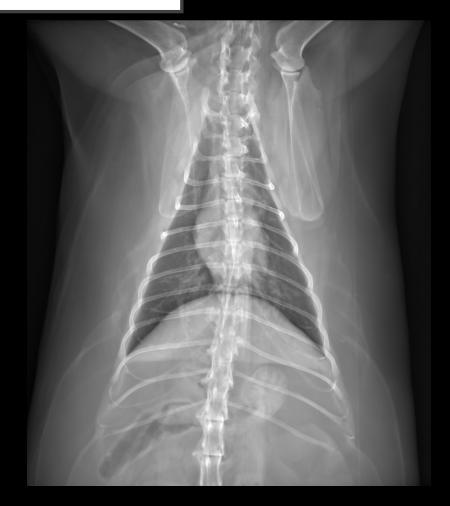

THE ABDOMEN

VETCT

A PARADIGM SHIFT

- Diaphragm
- Contrast
- Liver
- Spleen
- Stomach
- Small intestine
- Large intestine
- Kidney
- Bladder
- MSK



2 YO MN SHAR PEI WEIGHT LOSS, EATING POORLY AND WATERY DIARRHEA

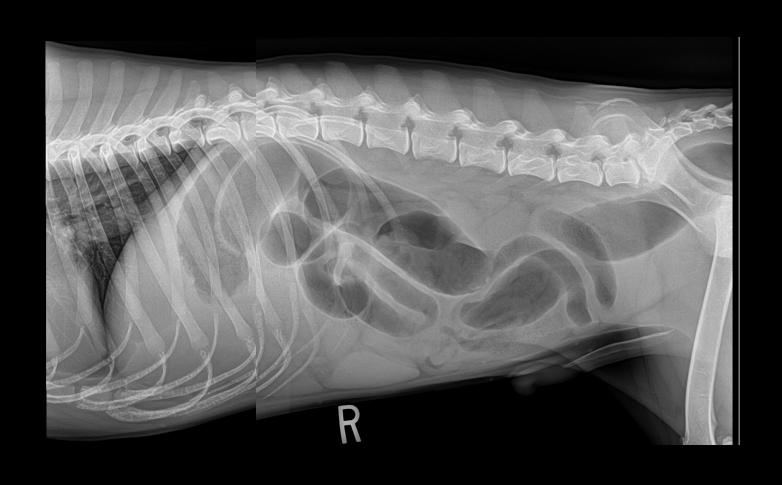

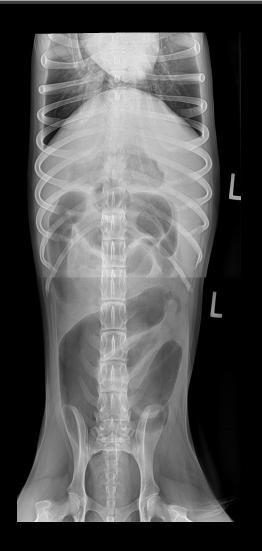



4 YO FS LAB ACUTE VOMITING

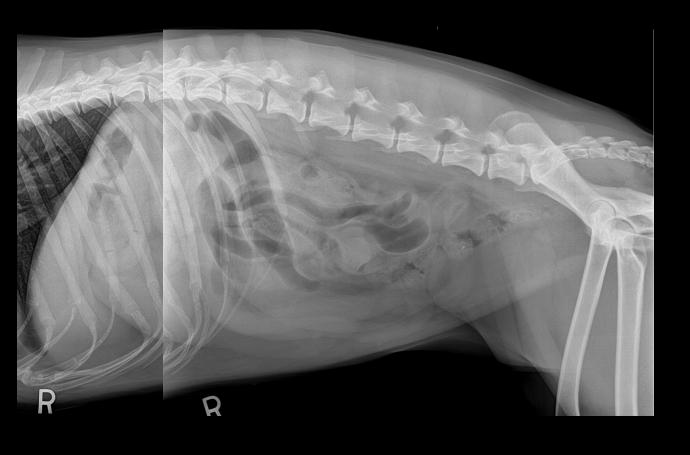

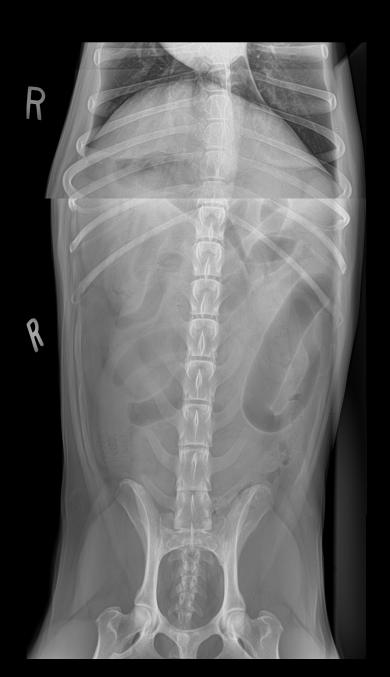



7 YO MC DANE ACUTE ABDOMEN AND H/O CCSM

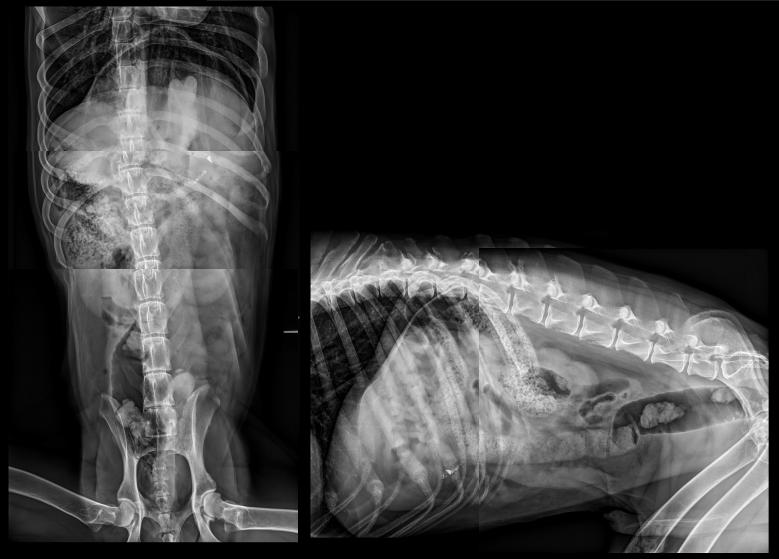

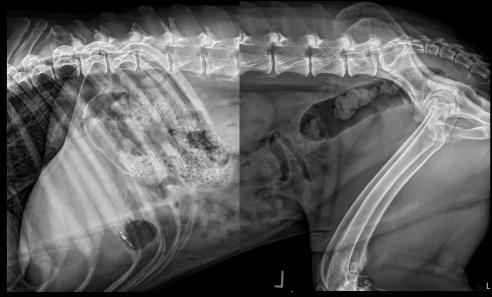



5 YO FS MBD VOMITING X 2 DAYS

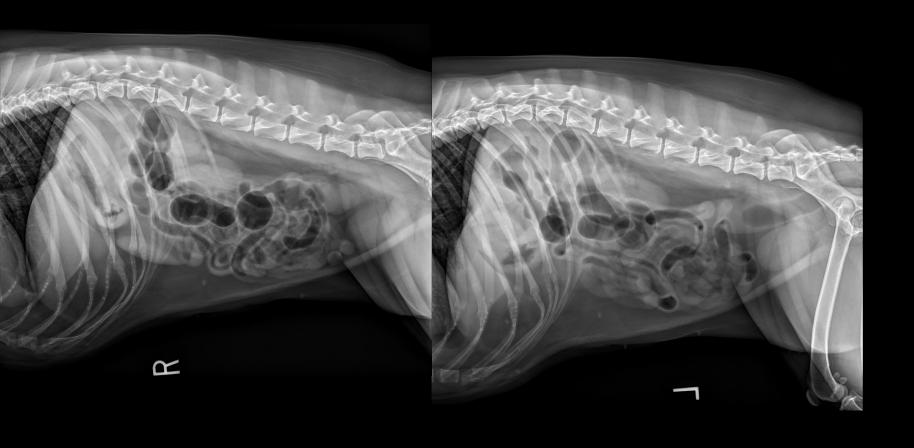

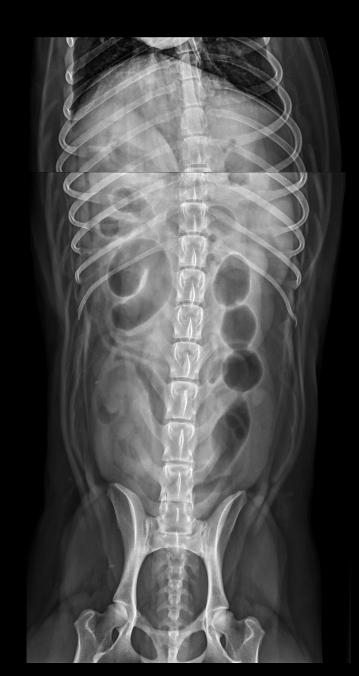



NEXT DAY

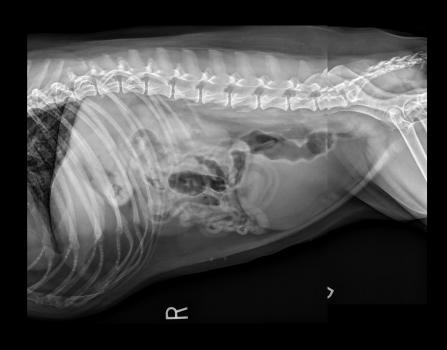

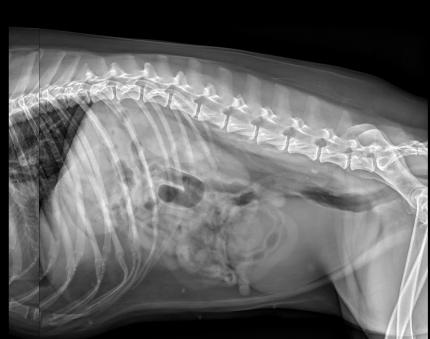

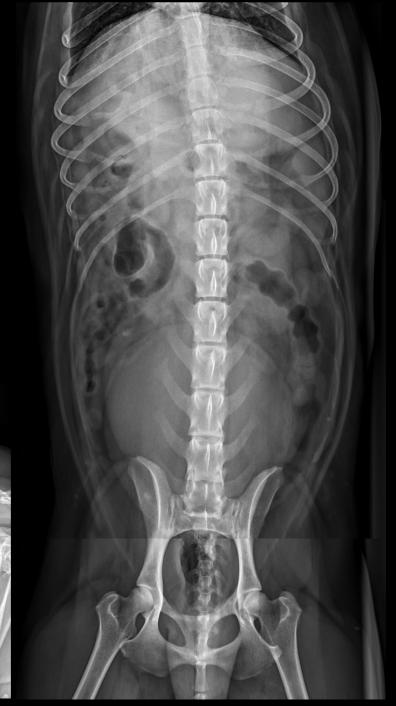



15 YO MN AMERICAN COCKER SPANIEL VOMITING

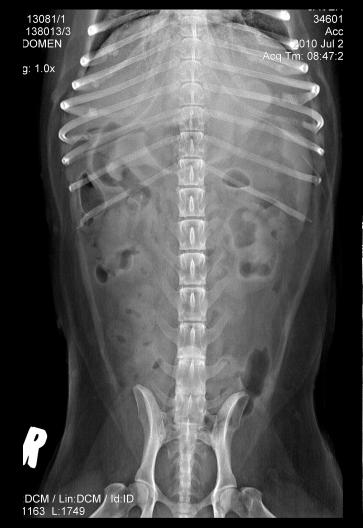

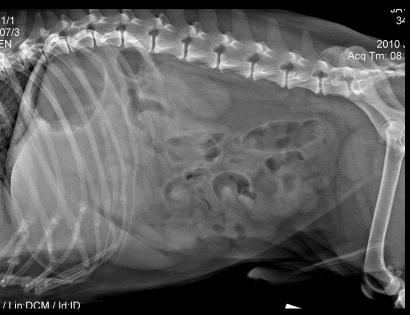

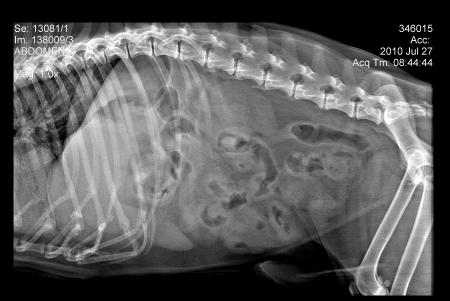



7 YO MC DSH INAPPETANT

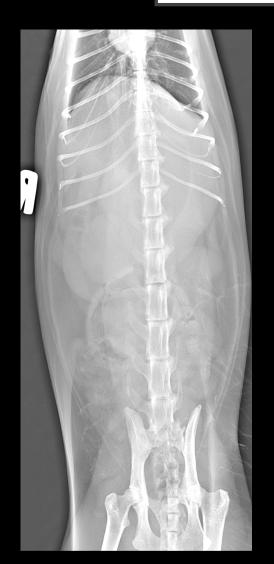

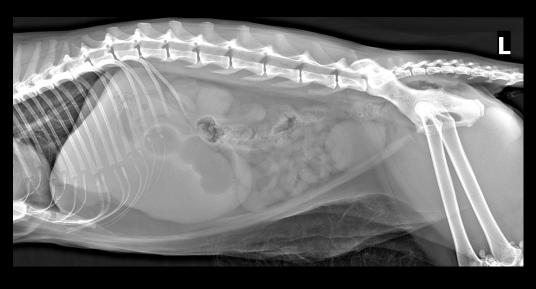

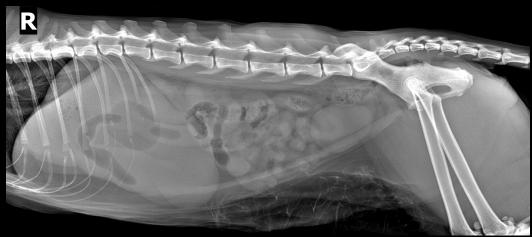



7 YO F COCKAPOO O NOTE PROGRESSIVE ABD DISTENTION

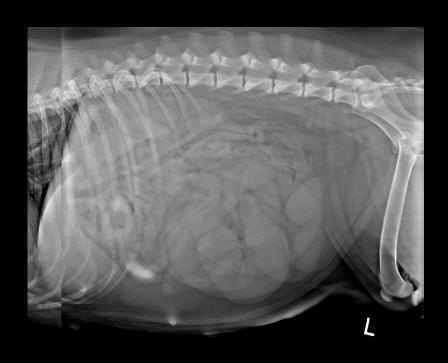

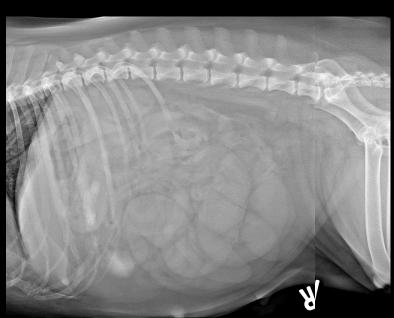

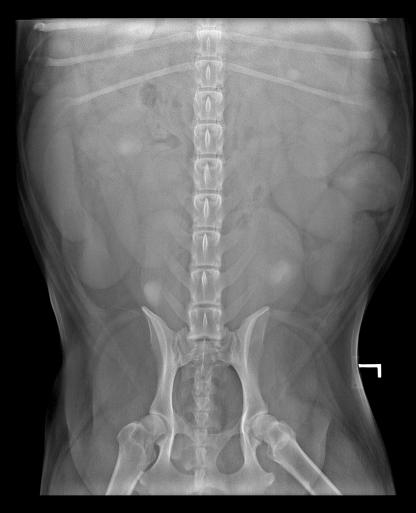



II YO MN GREAT DANE RETCHING

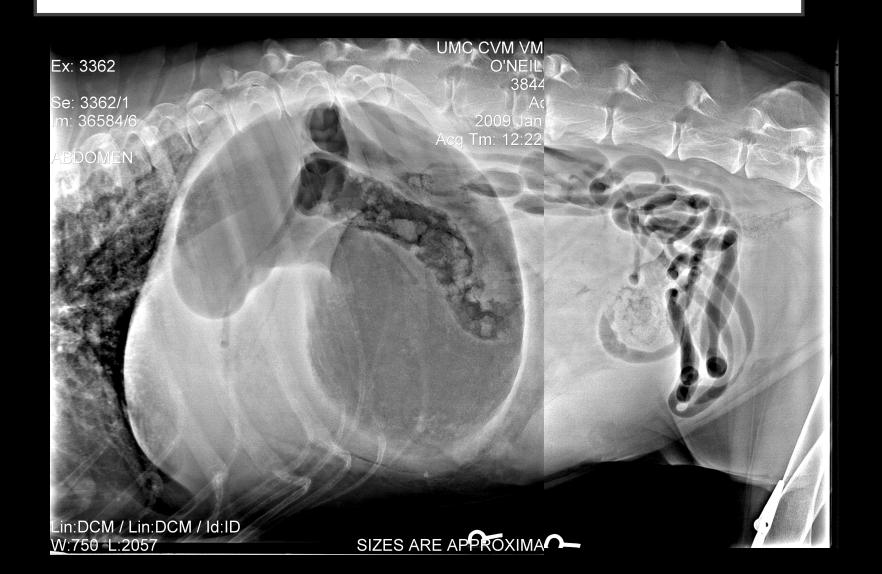

VETCT

7 MO M GREAT DANE 2 DAY H/O A, DP AND NOT DEFECATING

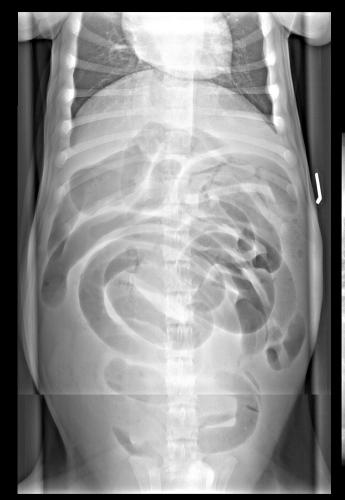

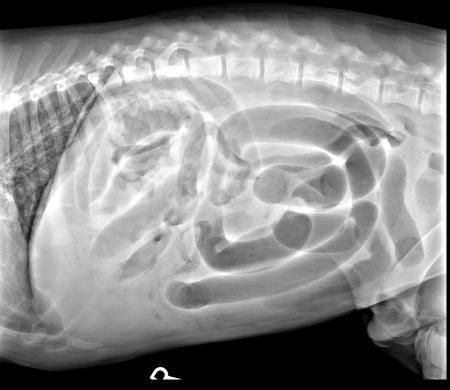

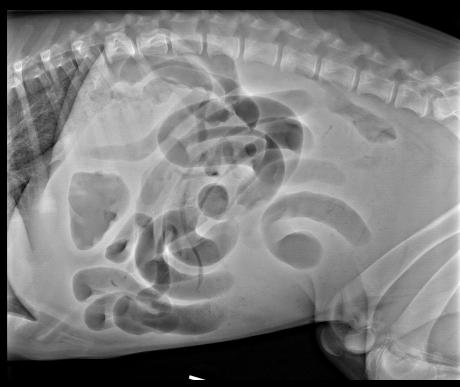



5 YO MC GREAT DANE STRANGURIA AND HEMATURIA

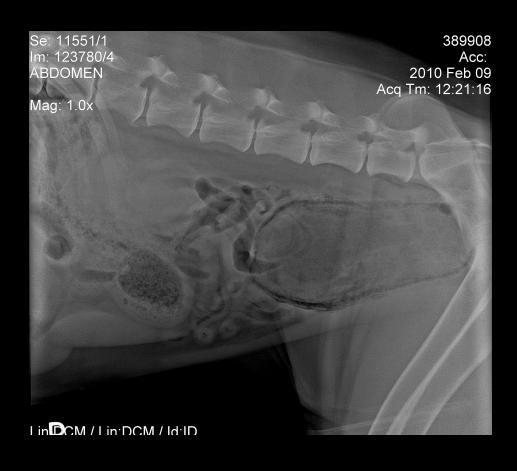

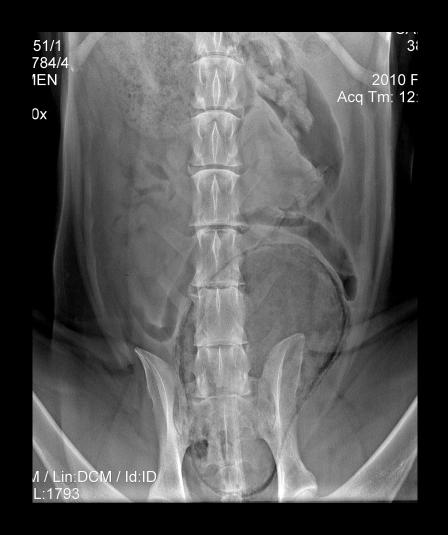



10 YO MN JRT PROGRESSIVELY HYPOREXIA X 2 DAYS, RECENT V

